為

肝膽篇圖

肝全形



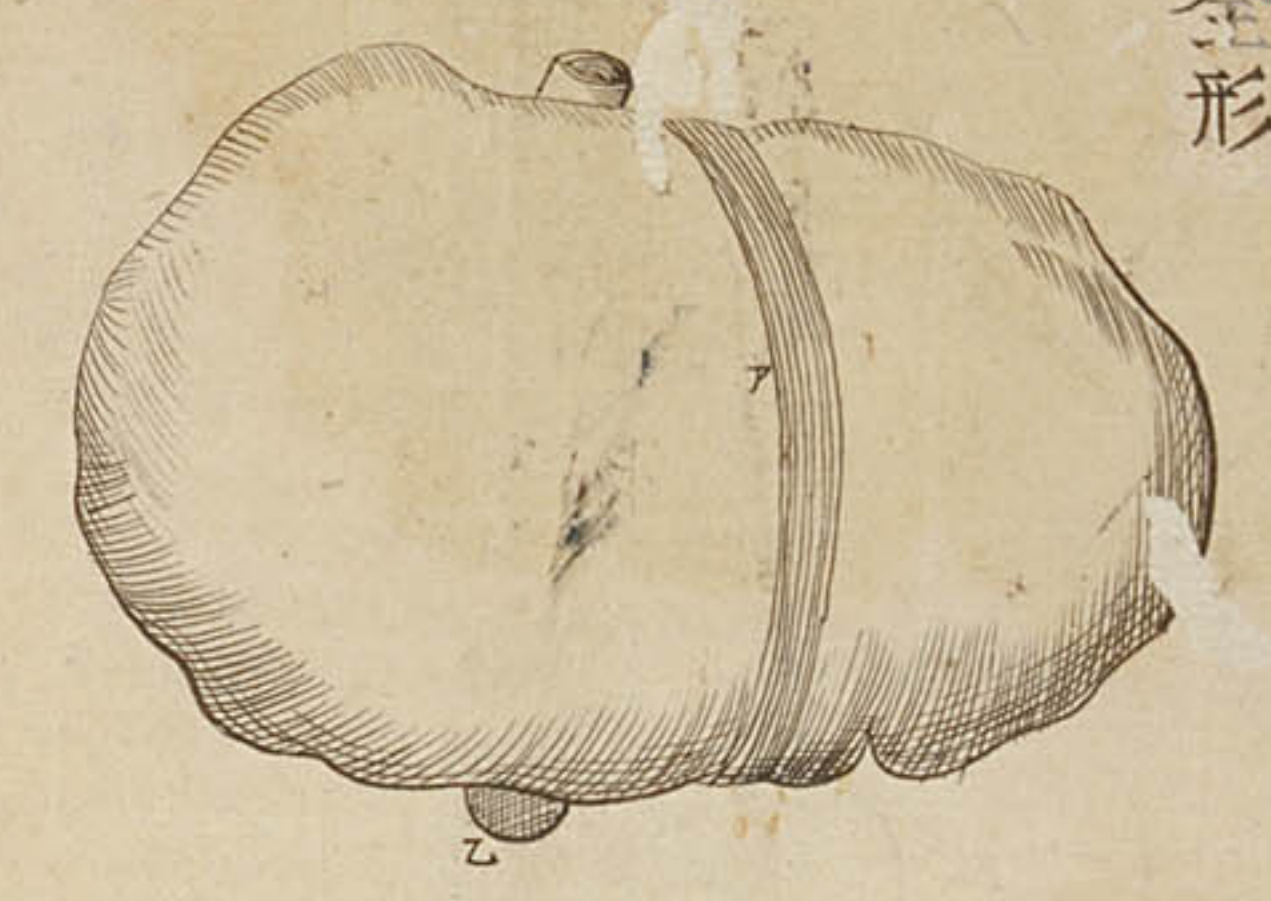

開膽示四膜



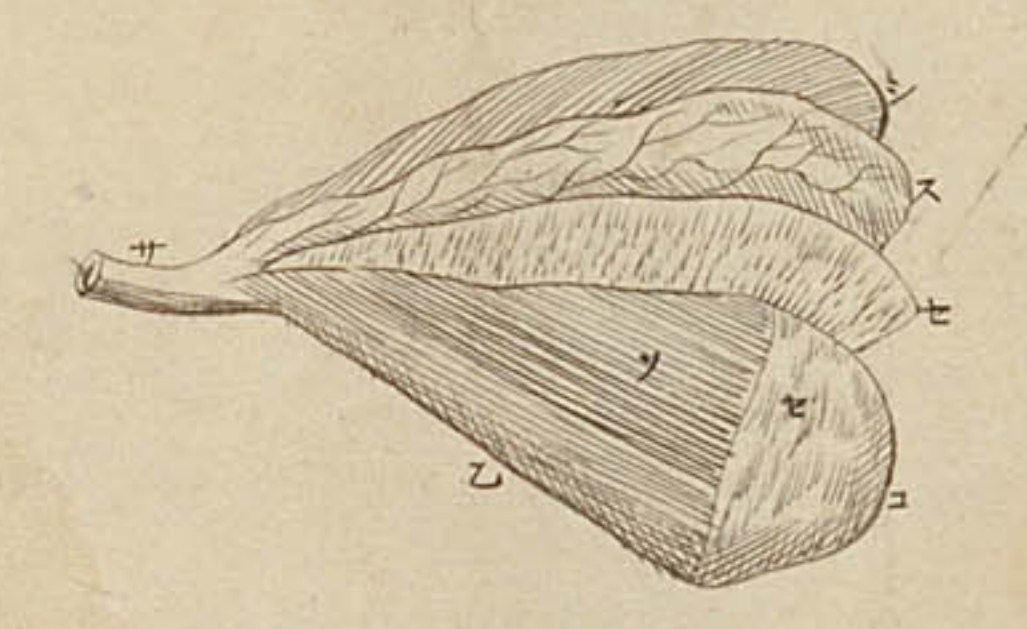

肝膽連續道剝膜視血脈



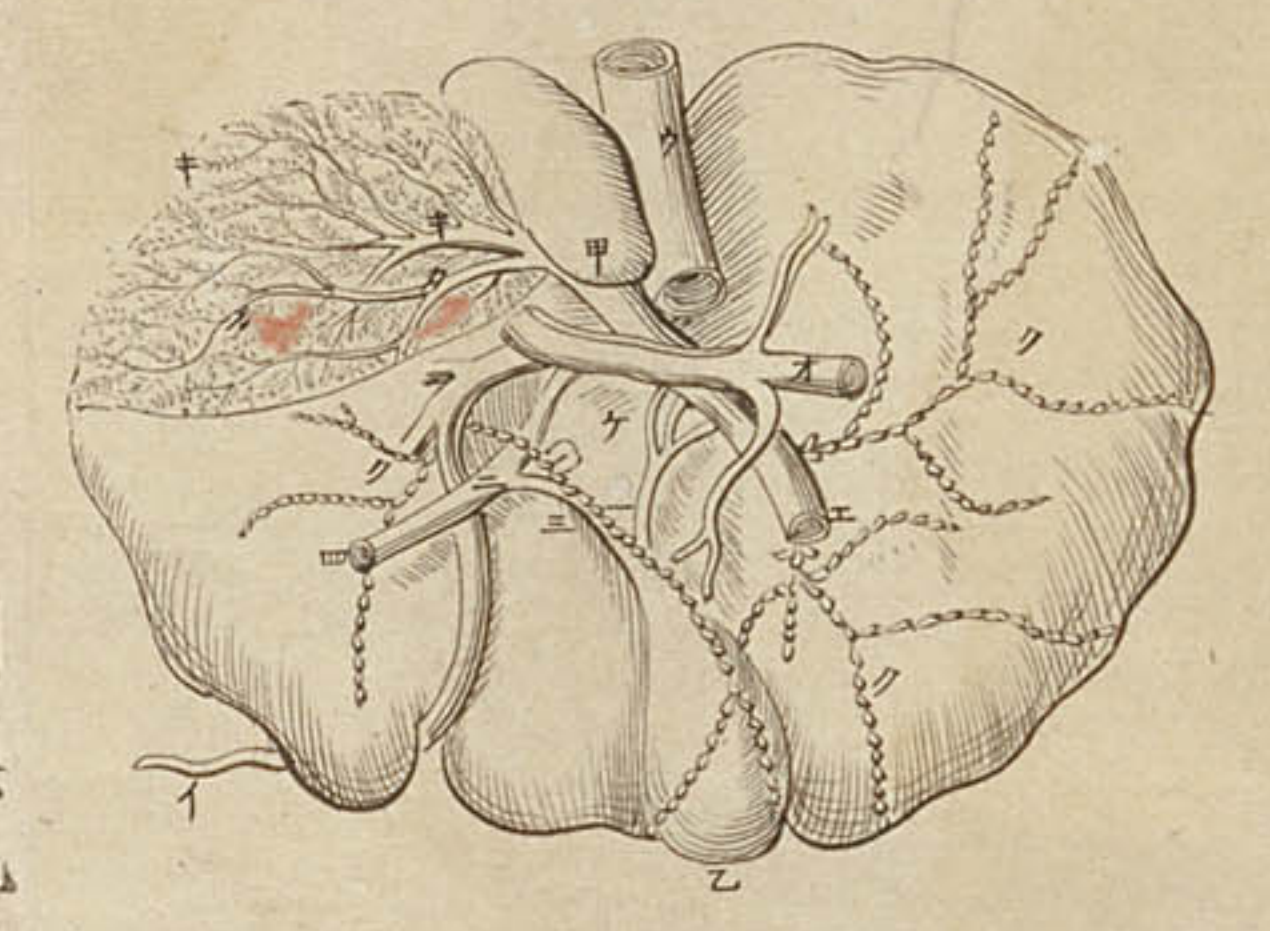

肝

肝

腎膀胱篇圖

腎全形



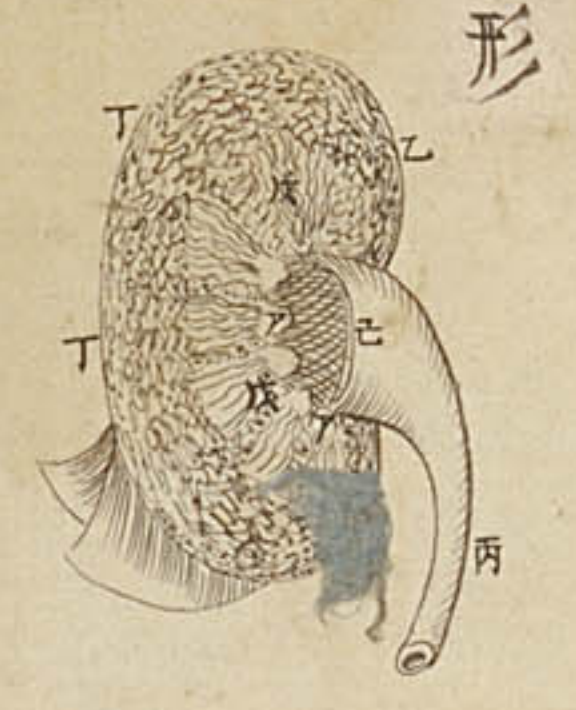

示膀胱子宮直腸連接

示膀胱陰莖直腸連接

開陰莖視小水管



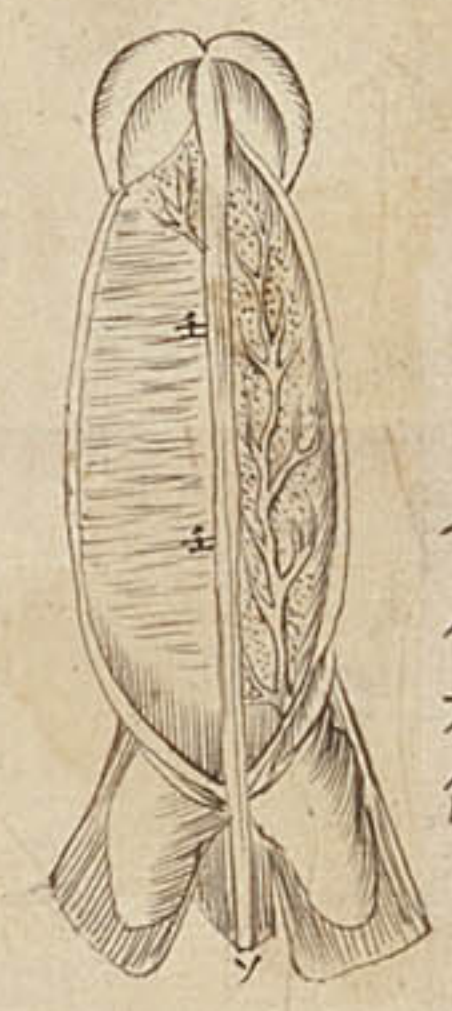

斷陰莖



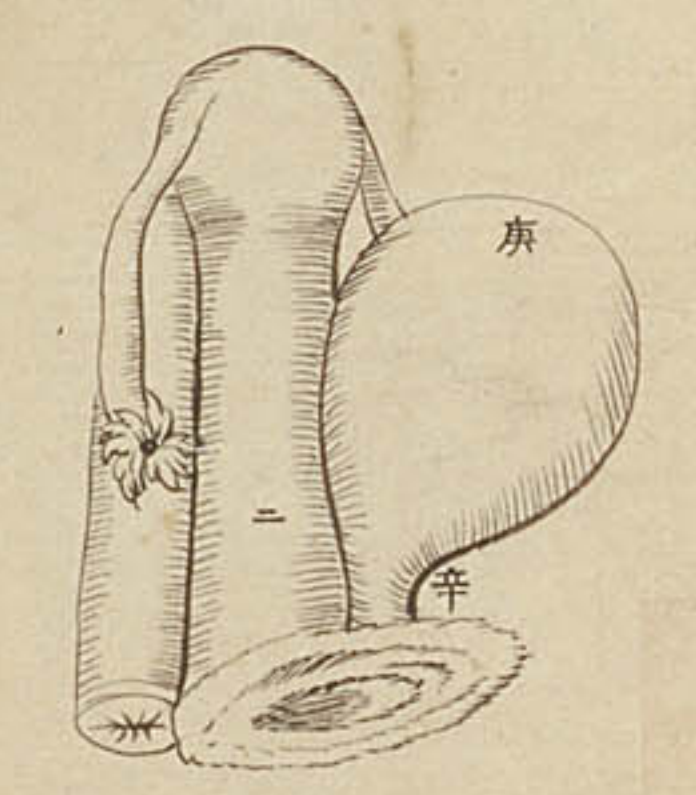

示腎膀胱關係  
原圖陰莖具全形  
今省略以避不典

